

BSGAR Mesenteric Panniculitis Survey



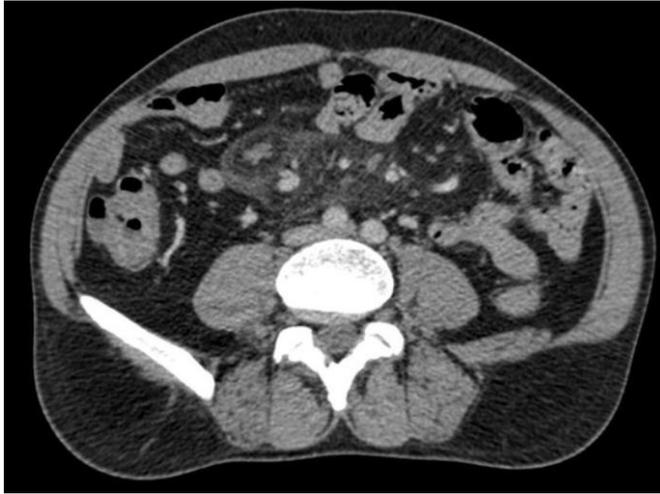

Mesenteric Panniculitis remains a problematic entity for radiologists reporting abdominal imaging.

Should we report it?

Does it preclude malignancy?

This survey aims to better understand how mesenteric panniculitis is currently reported and managed by UK radiologists, with a view to guiding future research and reporting practice.

Thank you in advance for your time in completing this 5-minute survey.



Dr Jon Perkins
Dr Rebecca Wiles
Dr Alessandro Antonella
Professor Steve Halligan

Open now until 31st March 2026